DR BANDA PRAKASH

18/08/2022 19:06:11

68 Years

Male

SRINIVASA HEART CENTRE,HNK,WGL.

Rate	66
RR	909
PR	156
QRSD	93
QT	409
QTcB	429
QTcF	422
--AXIS--	
P	47
QRS	8
T	114

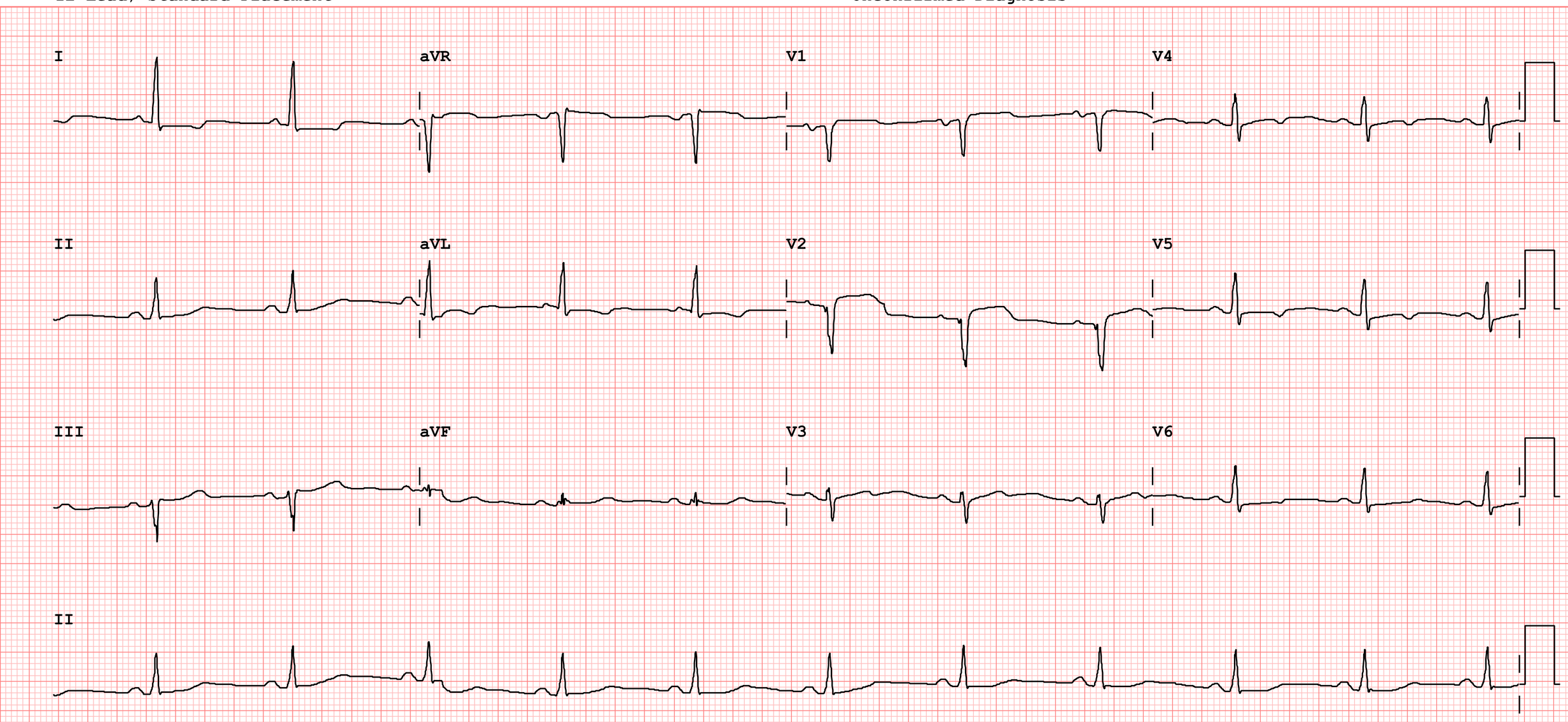
. SINUS RHYTHM.....normal P axis, V-rate 50- 99

. PROBABLE ANTEROSEPTAL INFARCT, RECENT.....Q, ST>0.15mV, T neg, V1-V2

- ABNORMAL ECG -

12 Lead; Standard Placement

Unconfirmed Diagnosis



Device:

Speed: 25 mm/sec

Limb: 10 mm/mV

Chest: 10.0 mm/mV

F 60~ 0.15-150 Hz

100B CL

P?